Les os du squelette



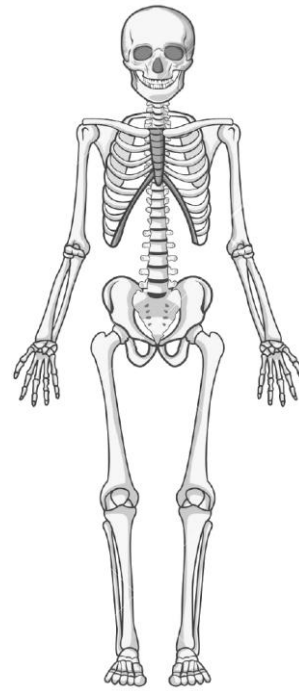

Les os du squelette

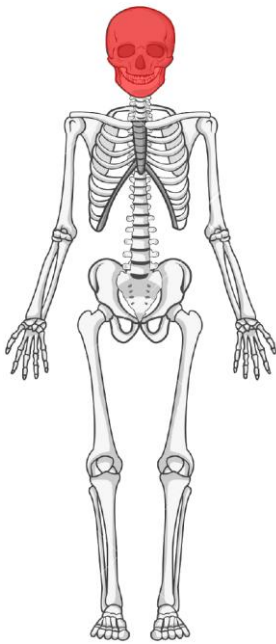

crâne

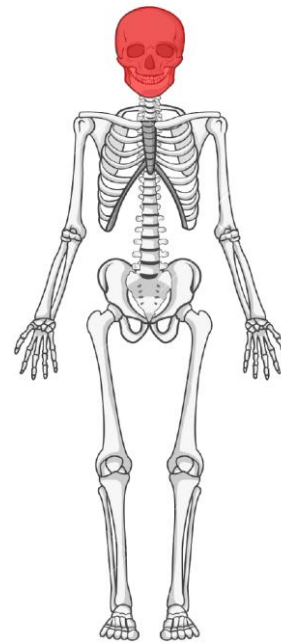

crâne

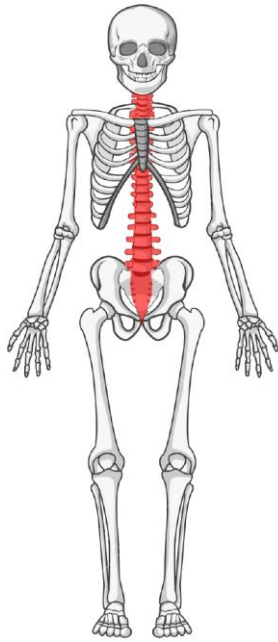

colonne vertébrale



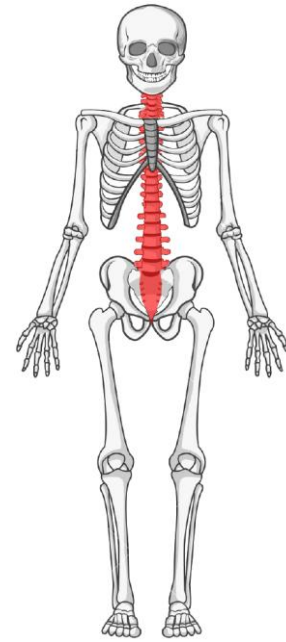

colonne vertébrale

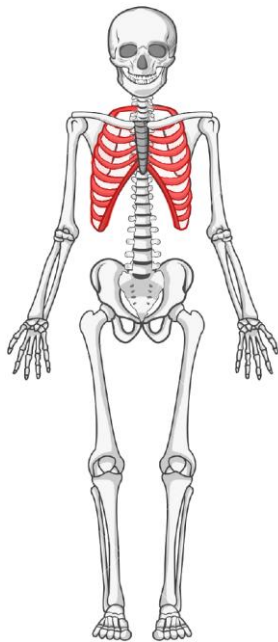

côtes

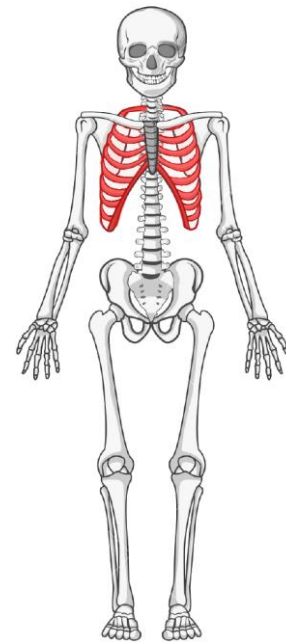

côtes

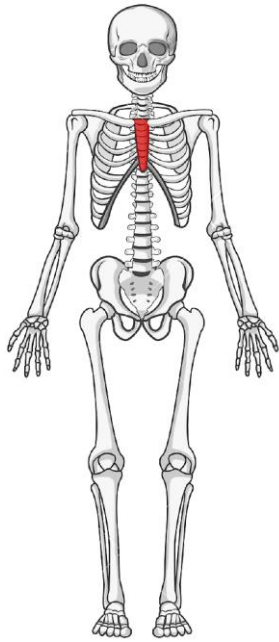

sternum



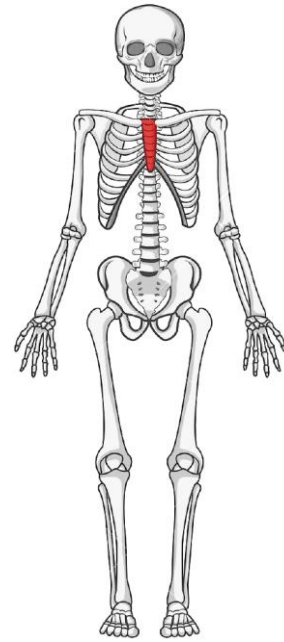

sternum

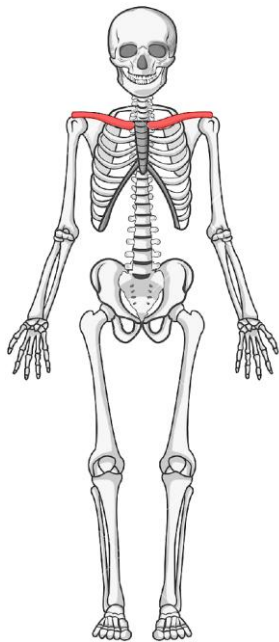

clavicule

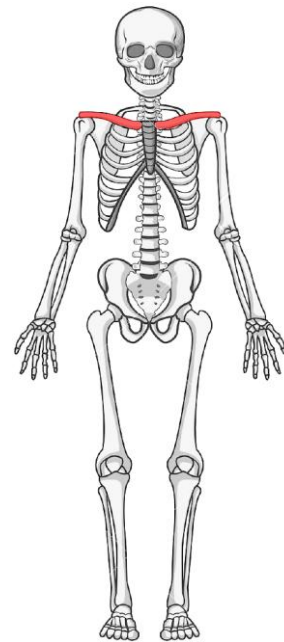

clavicule

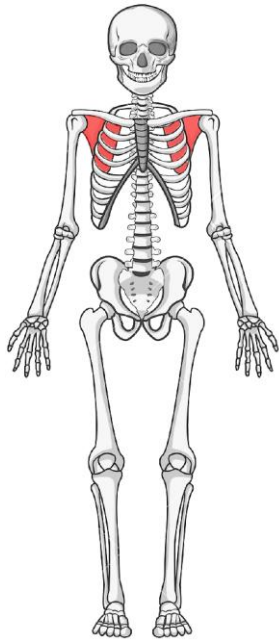

omoplate



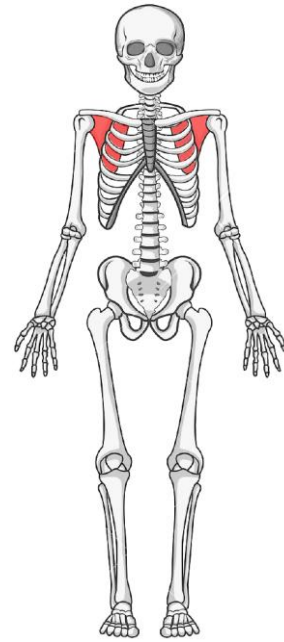

omoplate

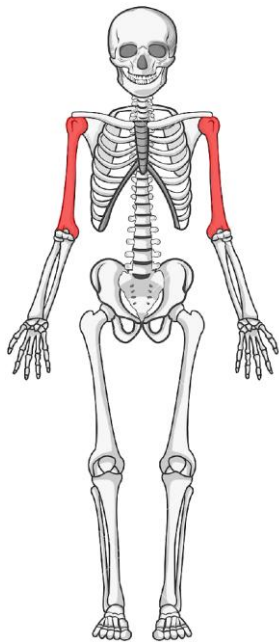

humérus

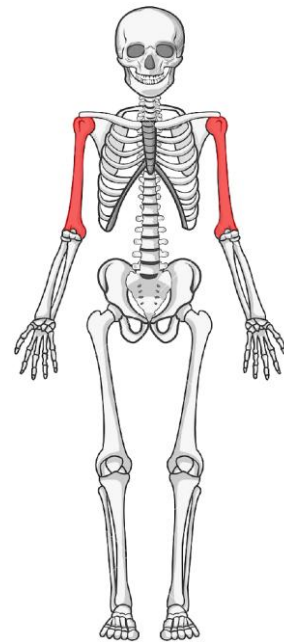

humérus

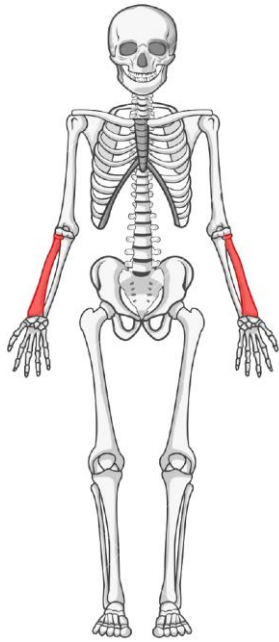

radius



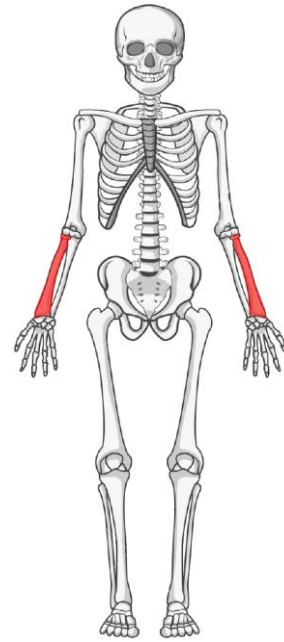

radius

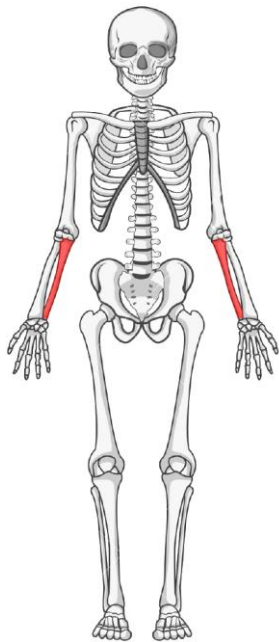

cubitus

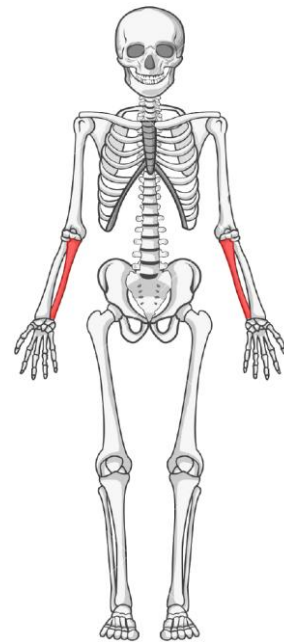

cubitus

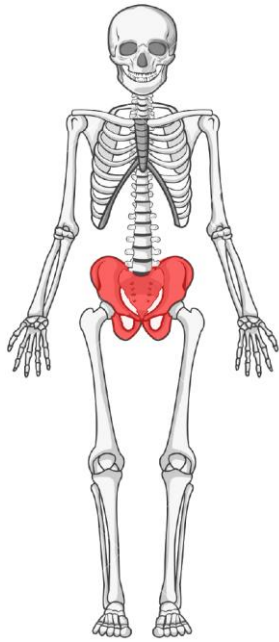

bassin



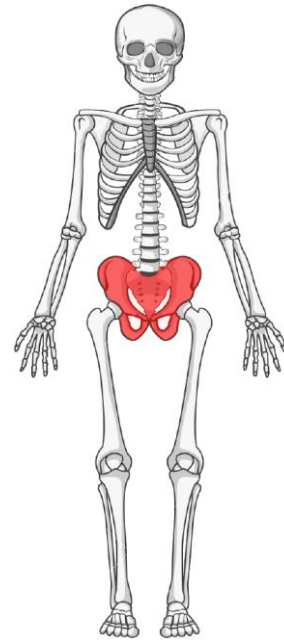

bassin

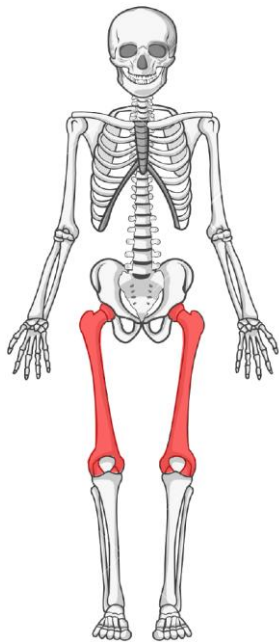

fémur

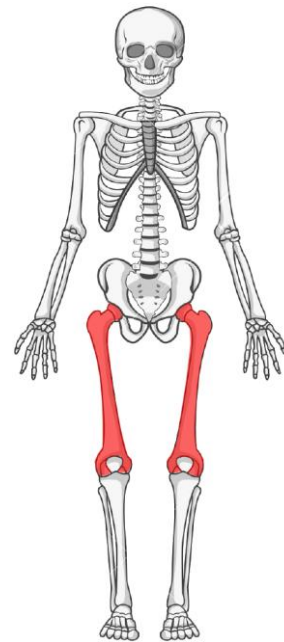

fémur

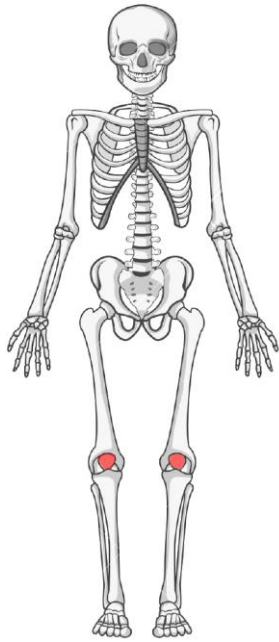

rotule



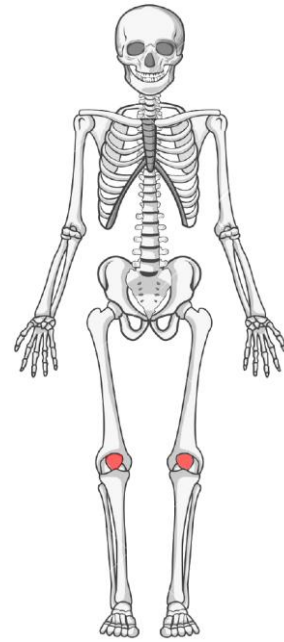

rotule

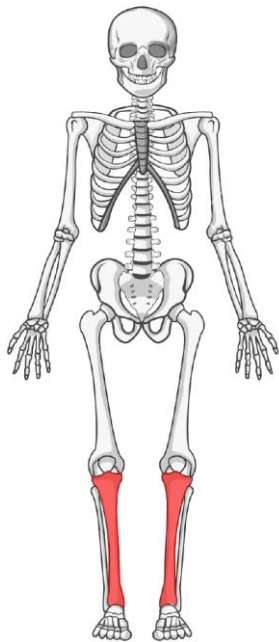

tibia

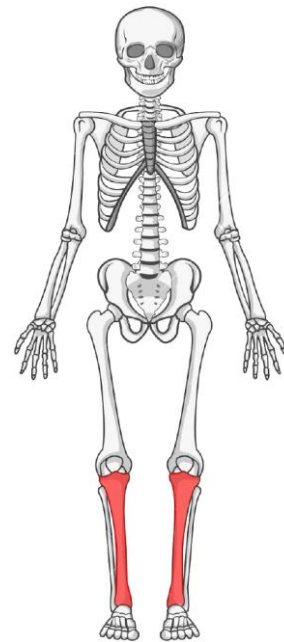

tibia





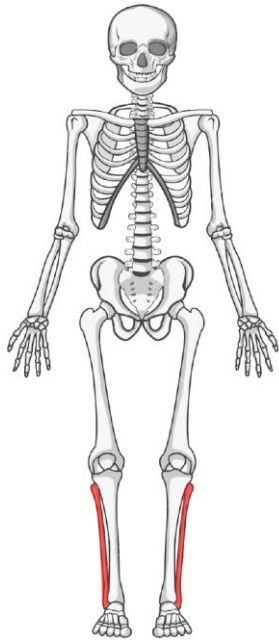

fibula



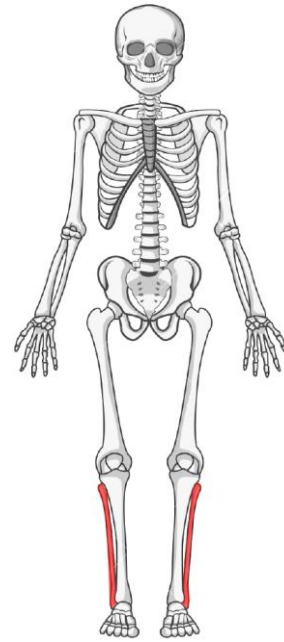

fibula

